C A S E R E P O R T

Implantation of a breathing pacemaker in a tetraplegic patient in Hong Kong

Jamie CM Lam 林頌眉 Carmen TK Ho 何紫筠 TL Poon 潘德鄰 HY Kwok 郭厚仁 Ripley K Wong 黄 潔 SW Chiu 趙瑞華 Mary SM Ip 葉秀文

A 38-year-old man had been tetraplegic and ventilator-dependent after sustaining a traumatic cervical spine fracture at the C1/C2 level in 1991, at the age of 22 years. He had been bedbound and mechanically ventilated since then. A multidisciplinary management team approached him in 2003 and helped him to become ambulatory and independent in his daily activities of living. We successfully implanted the diaphragm pacing stimulation system in this patient in 2004. Diaphragm pacing by phrenic nerve stimulation is well accepted in western countries, and has been in clinical application for children and adults for decades. Its use facilitates ambulation and improves the quality of life of tetraplegic individuals with chronic ventilatory failure.

Introduction

The concept of electrical pacing of the phrenic nerve was first proposed as a means of artificial respiration in the 17th century, but the use of diaphragm pacing stimulation systems for improving ventilator independence has only been in clinical practice in recent decades.¹ For children with congenital central hypoventilation syndrome, and those patients with high cervical spine injuries and chronic respiratory insufficiency, this is indeed an alternative to long-term positive pressure mechanical ventilation. These individuals are usually mentally competent and hoping to lead an independent life with mobility. Diaphragm pacing offers important advantages to a carefully selected group of patients with respiratory paralysis. A thorough preoperative evaluation with well-planned procedures for surgical implantation, and proper postoperative care will lead to a successful outcome.²

Case report

A 22-year-old healthy man sustained a traumatic fracture of the cervical spine at the level of C1/C2 when doing some exercises in the gymnasium in June 1991. He lost consciousness when he fell to the ground, and was brought to the hospital by ambulance. A computed axial tomographic scan of his cervical spine confirmed a high cervical spine injury. He remained in a tetraplegic state with chronic ventilatory failure. Rehabilitation was started but he remained ventilator-dependent, totally dependent in his daily activities of living, and had to stay in the orthopaedics ward.

Key words Electric stimulation therapy; Quadriplegia; Quality of life; Spinal cord injuries

Hong Kong Med J 2009;15:230-3

Queen Mary Hospital, The University of Hong Kong, Hong Kong: **University Department of Medicine** ICM Lam. MBCP. FHKAM (Medicine) CTK Ho, MRCP, FHKAM (Medicine) MSM Ip, MD, FHKAM (Medicine) Department of Orthopaedics and Traumatology TL Poon, FRCS, FHKAM (Surgery) HY Kwok, FRCS, FHKAM (Surgery) Department of Speech Therapy, Queen Mary Hospital, Hong Kong RK Wong, BSc Cardiothoracic Surgical Unit, The Grantham Hospital, Hong Kong SW Chiu, FRCS, FHKAM (Surgery)

> Correspondence to: Dr JCM Lam E-mail: lamcmj@hkucc.hku.hk

In 2003, a multidisciplinary management team of doctors, nurses and therapists, including orthopaedic and rehabilitation consultants, respiratory physicians, cardiothoracic surgeons, speech therapists, physiotherapists, and occupational therapists started planning for the implantation of a breathing pacemaker to improve his independence and mobility. He was assessed by a dentist for oral hygiene, a speech therapist for swallowing and speech, a neurologist for bilateral phrenic nerve function, and a clinical psychologist for his psychological status. It is important to test phrenic nerve function preoperatively because using phrenic nerve stimulation to instigate diaphragmatic muscle contraction is only possible if both phrenic nerves are viable. They are tested using percutaneous electrical stimulation at the neck, which causes diaphragmatic contraction, recorded as a signal on electromyography. This test requires expertise for its performance and interpretation. He also had a chest X-ray (Fig a) and arterial blood gases done preoperatively (ventilator settings: controlled mechanical ventilation mode, respiratory rate 12/minute, tidal volume 440 mL, fraction of inspired oxygen 0.21), revealing a pH of 7.45, Po₂ of 186 mm Hg, Pco₂ of 24 mm Hg, bicarbonate (HCO₃) of 16 mmol/L, and base excess (BE) of -6 mmol/L.

Cardiothoracic surgeons implanted the breathing pacemaker system (Avery Biomedical Devices Inc., New York, US) into his phrenic nerves bilaterally, with a thoracoscope inserted in the 7th intercostal space at the anterior axillary line, and two anterior thoracotomies over the 3rd intercostal space on the left and the 2nd intercostal

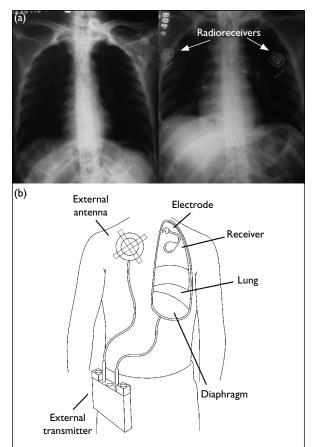

FIG. (a) Chest X-rays before and after implantation of the diaphragm pacing stimulation system. The arrows indicate the positions of the radioreceivers. (b) A schematic diagram of the internal and external components of the diaphragm pacing stimulation system (with permission from Avery Biomedical Devices Inc., New York, US)

space on the right. One electrode was sutured to each phrenic nerve and the paired radioreceivers were implanted in subcutaneous pockets in the upper chest. The chest X-ray was repeated postoperatively; there was no pneumothorax, and two radioreceivers were seen over the upper chest (Fig a). The pacing system was functioning well postoperatively, both left and right pacers worked independently but in synchrony, however, the electrical stimuli required for the diaphragmatic contraction on either side differed. He began pacing exercises 1 month after the operation, when the chest wounds had healed and the pacing wires were well stationed in the diaphragms and not so easily dislodged with muscle contraction. His arterial blood gases taken at the time were: pH 7.43, Po, 96 mm Hg, Pco, 26 mm Hg, HCO, 21 mmol/L, and BE -1 mmol/L. His diaphragms had not been in active use for years and failed to achieve a static tidal volume initially because of prolonged deconditioning, so the duration of pacing was increased gradually, day by day, over the first 6 months. His tidal volume was monitored with a portable respirometer on his

為香港一名癱瘓病人植入呼吸起搏器

一名38歲男子於1991年(22歲)因意外導致頸椎C1/C2骨折脱位, 自此四肢癱瘓,須臥床及倚賴呼吸器維持生命。2003年一跨部門小組 計劃為這名病人進行治理,使他毋須臥床,並可獨立處理日常生活。 2004年該小組成功為他植入膈肌起搏刺激系統。這種利用刺激膈神經 原理的膈肌起搏器,在西方國家中被廣泛接納,數十年來一直臨床應 用在兒童和成人身上。對於長期倚賴呼吸器的癱瘓病人來說,此技術 可提高他們的活動能力,並改善生活質素。

tracheostomy while he was being paced. He was also taught to speak with a speaking valve capped on his tracheostomy, as guided by the speech therapist, while using diaphragm pacing. Occupational therapists also modified his automatic wheelchair to enable power steering using his chin mounted on the control panel, and the physiotherapists tried to increase his exercise endurance and train him in postural adaptations as he also suffered from autonomic dysfunction.

Today, he can talk and be more interactive with his environment and the people around him. He leads an independent life when using the pacers for over 10 hours during the day. This has facilitated ambulation markedly, as he can use the breathing pacemaker while sitting in his automatic wheelchair, and participate in various activities outside the hospital. His exercise endurance and autonomic adaptations are much improved, in particular, his postural-related blood pressure changes.

Discussion

Clinical use of diaphragm pacing was first reported in 1972, and it has been shown to reduce the incidence of pulmonary infections when compared to mechanical ventilation.3 It was conducted using low-frequency electrical stimulation at a slow respiratory rate to condition the diaphragm muscle against fatigue in order to maintain ventilation.⁴ There have been a number of case series^{5,6} and long-term follow-up studies reporting the success of its clinical application to achieve complete stable ventilation, and to improve the prognosis and life quality of patients with severe chronic respiratory failure.7 Most patients are able to speak while being paced. A programme consisting of careful patient selection, meticulous surgical techniques, adequate training in the use of the device, and regular follow-up will contribute to a successful outcome.

The diaphragm pacing system used on our patient is currently approved by the Food and Drug Administration (FDA) in the United States.⁸ It has both internal and external components (Fig b). The system consists of internal electrodes sutured to

	Mechanical ventilator	Diaphragm pacing stimulation system
Cost (HK\$)	130 000	600 000
Power supply	Major household electrical supply	Disposable 9V external battery
Battery life	Backup internal battery: 8 hours	400 hours
Surgery involved	Tracheostomy under local anaesthesia	Placement of electrodes and radioreceivers in chest under general anaesthesia
Duration of surgery	30 minutes	2-4 hours
Weight	10 kg	1 kg
Lifespan	10-15 years	Life
Speech	No	Yes

TABLE. Comparisons between the use of mechanical ventilation and the diaphragm pacing stimulation system for tetraplegic patients

the phrenic nerves on both sides and connected to radioreceivers placed under the skin in the chest bilaterally. An external transmitting box is connected to an antenna that is taped over the surface of the skin, just above the subcutaneous receiver on either side. The transmitting box is battery powered, sending stimuli via the antennae to the receiver implants which translate radio waves into stimulating pulses that are delivered to phrenic nerves by the electrodes. This initiates the ventilatory cycle: the diaphragm muscles contract and produce the inhalation phase of breathing. The transmitter then stops generating signals, allows the diaphragms to relax, and the exhalation phase occurs, producing a normal breathing pattern. This is an expensive device, and the implantation requires an invasive procedure, therefore, detailed pre-implantation evaluation is mandatory. Good surgical candidates should have normal cognitive function, complete respiratory failure without recovery for more than 3 months but have good lung function (assessed with chest X-rays and arterial blood gases), and intact phrenic nerves.

This portable breathing system has been proven useful in both children and adults.9 Specific indications for consideration of the implantation of a breathing pacemaker system include patients who have high cervical spine injuries and congenital central hypoventilation syndrome, the former being the more common cause reported in the literature.¹⁰ Congenital central hypoventilation syndrome is a rare syndrome present from birth, and is defined as the failure of automatic control of breathing. People with this condition require lifelong ventilatory support during sleep, and approximately one third require ventilatory support 24 hours a day. Assisted ventilation with diaphragm pacing has been shown to improve quality of life as it helps increase mobility tremendously. Its use also optimises normal neurodevelopmental changes in children, thus enhancing their ability to achieve independent living.11

There are problems associated with the implantation of this pacing system, such as infection surgical approach, dislodgement of the pacer electrode, and malfunction of the hardware. Patients who have not had a functioning diaphragm for 6 months, especially those who have had paralysed diaphragms for 2 or more years, require a period of diaphragm conditioning that may last up to 9 months before achieving optimal diaphragm function with pacing. Continuous stimulation of the phrenic nerves may induce diaphragmatic fatigue and, occasionally, irreversible damage to the lower motor neuron.12 Conditioning requires gradually increasing the duration of pacing time per hour during the day, using low-frequency stimulation and a slow respiratory rate, and monitoring the tidal volume with a respirometer, as well as the abdominal excursion, clinically. Patients should continue to receive mechanical ventilatory support while the pacing frequency is increased until they can breathe with the pacers alone.

Diaphragm pacing has evolved as an important therapeutic modality in a small group of carefully selected patients with severe chronic respiratory failure. These subjects can become substantially ventilator-independent if using the pacer 24 hours a day, and some may work or study during the day, enabling a much better quality of life. Recent advancements in technology have led to the development of the 'NeuRx diaphragm pacing stimulation system', recently approved by the FDA in the US. Its electrodes have been designed for implantation into the diaphragm muscles rather than the phrenic nerves. This procedure can be done on an out-patient basis, and it takes approximately 2 hours using a laparoscopic approach.^{13,14} This permits avoidance of a thoracotomy with its associated peri-operative morbidity and scarring, and thus encourages wider utilisation of diaphragm pacing in suitable candidates,¹⁵ but expertise in this field is required.

Conclusion

Use of a diaphragm pacing stimulation system is a viable alternative to mechanical ventilation and pulmonary complications following a thoracic in tetraplegic patients with chronic respiratory insufficiency (Table). Implantation of the diaphragm ease their integration into society. A multidisciplinary pacers in appropriate subjects can lead to independent team approach is crucial for achieving a successful living, enhanced mobility, better quality of life, and

outcome.

References

- 1. Chervin RD, Guilleminault C. Diaphragm pacing: review and reassessment. Sleep 1994;17:176-87.
- 2. Chervin RD, Guilleminault C. Diaphragm pacing for respiratory insufficiency. J Clin Neurophysiol 1997;14:369-77.
- 3. Glenn WW, Holcomb WG, McLaughlin AJ, O'Hare JM, Hogan JF, Yasuda R. Total ventilatory support in a quadriplegic patient with radiofrequency electrophrenic respiration. N Engl J Med 1972;286:513-6.
- Glen WW, Phelps ML. Diaphragm pacing by electrical stimulation of the phrenic nerve. Neurosurgery 1985;17:974-84.
- 5. Garrido-Garcia H, Mazaira Alvarez J, Matin Escribano P, et al. Treatment of chronic ventilatory failure using a diaphragmatic pacemaker. Spinal Cord 1998;36:310-4.
- 6. Campbell DA, Homan SD, McCulloch GA, Stern LM, Leckie WJ. Phrenic nerve pacing in two young quadriplegic ventilator-dependent patients. Aust N Z J Med 1992;22:463-8
- 7. Elefteriades JA, Quin JA, Hogan JF, et al. Long-term followup of pacing of the conditioned diaphragm in quadriplegia. Pacing Clin Electrophysiol 2002;25:897-906.
- 8. Implanted breathing pacemaker system. Instruction manual 2004. New York: Avery Biomedical Devices Inc; 2004.

- 9. Weese-Mayer DE, Silvestri JM, Kenny AS, et al. Diaphragm pacing with a quadripolar phrenic nerve electrode: an international study. Pacing Clin Electrophysiol 1996;19:1311-9
- 10. Glenn WW, Brouillette RT, Dentz B, et al. Fundamental considerations in pacing of the diaphragm for chronic ventilatory insufficiency: a multi-center study. Pacing Clin Electrophysiol 1988;11:2121-7.
- . Chen ML, Tablizo MA, Kun S, Keens TG. Diaphragm pacers as a treatment for congenital central hypoventilation syndrome. Expert Rev Med Devices 2005;2:577-85.
- 12. Nishino T. Problems associated with diaphragm pacing. Respiration 2002;69:12-3.
- 13. The NeuRx Diaphragm Pacing Stimulation (DPS) System, July 2008. Synapse Biomedical Co website: www. synapsebiomedical.com/products/neurx.shtml. Accessed Jul 2008.
- 14. DiMarco AF, Onders RP, Ignagni A, Kowalski KE, Mortimer JT. Phrenic nerve pacing via intramuscular diaphragm electrodes in tetraplegic subjects. Chest 2005;127:671-8.
- 15. Onders RP, Elmo MJ, Ignagni AR. Diaphragm pacing stimulation system for tetraplegia in individuals injured during childhood and adolescence. J Spinal Cord Med 2007;30(Suppl 1):25S-29S.